

A new case of de novo 19p13.2p13.12 deletion in a girl with overgrowth and severe developmental delay

Abdelhafid Natiq, Siham Chafai Elalaoui, Sevrine Miesch, Céline Bonnet,

Philippe Jonveaux, Saaïd Amzazi, Abdelaziz Sefiani

▶ To cite this version:

Abdelhafid Natiq, Siham Chafai Elalaoui, Sevrine Miesch, Céline Bonnet, Philippe Jonveaux, et al.. A new case of de novo 19p13.2p13.12 deletion in a girl with overgrowth and severe developmental delay. Molecular Cytogenetics, 2014, 7, pp.40. 10.1186/1755-8166-7-40. hal-01687084

HAL Id: hal-01687084 https://hal.univ-lorraine.fr/hal-01687084

Submitted on 18 Jan 2018 $\,$

HAL is a multi-disciplinary open access archive for the deposit and dissemination of scientific research documents, whether they are published or not. The documents may come from teaching and research institutions in France or abroad, or from public or private research centers. L'archive ouverte pluridisciplinaire **HAL**, est destinée au dépôt et à la diffusion de documents scientifiques de niveau recherche, publiés ou non, émanant des établissements d'enseignement et de recherche français ou étrangers, des laboratoires publics ou privés.

CASE REPORT



Open Access

A new case of de novo 19p13.2p13.12 deletion in a girl with overgrowth and severe developmental delay

Abdelhafid Natiq^{1,3*}, Siham Chafai Elalaoui^{1,2}, Sevrine Miesch⁴, Celine Bonnet⁴, Philippe Jonveaux⁴, Saaïd Amzazi³ and Abdelaziz Sefiani^{1,2}

Abstract

Background: We report clinical and molecular cytogenetic characterization of a 2 year-old girl with 19p13.2p13.12 microdeletion and compare her clinical features with those of three other patients reported before.

Result: Array comparative genomic hybridization (aCGH) revealed in the present patient a de novo microdeletion of 1.45 Mb within 19p13.2p13.12. The deletion includes seven OMIM genes: *MAN2B1, RNASEH2A, KLF1, GCDH, NFIX, CACNA1A and CC2D1A*.

Discussion: The present case and three other patients with partially overlapping 19p13 microdeletion share the following features: psychomotor and language delay, intellectual disability, seizures, hypotonia, skeletal anomalies and facial dysmorphism. The smallest region of overlapping between all four reported patients is around 300 kb and spans only two genes: *NFIX* and *CACNA1A*. Their haploinsufficincy could be the base for the phenotype -genotype correlation.

Keywords: Overgrowth, Psychomotor delay, 19p13.2p13.12 deletion, Array comparative genomic hybridization

Background

Array comparative genomic hybridization (aCGH) has allowed for identification of the underlying molecular bases for numerous patients with multiple congenital anomalies. De novo microdeletion 19p13 detected by aCGH is rarely reported [1-4]. However, all yet known patients had intellectual disability and multiple congenital anomalies.

We report clinical and molecular cytogenetic characterization of a 2 year-old girl with a 19p13.2 to 19p13.12 microdeletion and compare her clinical features with those of three other patients [1,2,4]. The phenotype is mainly characterized by psychomotor and language delay, intellectual disability, seizures, hypotonia, skeletal anomalies and facial dysmorphism. The shortest region of overlap (SRO) extending for about

300 Kb between the four cases contains candidate genes responsible for their common phenotype (severe developmental delay, seizures, and skeletal anomalies). This microdeletion encompasses seven OMIM genes, among which two (*NFIX* and *CACNA1A*) could be the candidate genes for the genotype-phenotype relationship.

Case presentation

Case report

The female patient was born at 36 weeks of gestational age to Moroccan consanguineous parents (first degree) with non-contributive familial history. She was referred to genetic consultation for suspicion of Angelman syndrome. She is the fifth liveborn to a 44-year-old mother and 55-year-old father. The mother was followed for chronic myeloid leukemia and was taking Imatinib during her pregnancy (400 mg/day). Still, pregnancy was without reported complications. Birth weight and length



© 2014 Natiq et al.; licensee BioMed Central Ltd. This is an Open Access article distributed under the terms of the Creative Commons Attribution License (http://creativecommons.org/licenses/by/4.0), which permits unrestricted use, distribution, and reproduction in any medium, provided the original work is properly credited. The Creative Commons Public Domain Dedication waiver (http://creativecommons.org/publicdomain/zero/1.0/) applies to the data made available in this article, unless otherwise stated.

^{*} Correspondence: abdelnat@yahoo.fr

¹Département de Génétique Médicale, Institut National d'Hygiène, Rabat, Morocco

³Faculté des Sciences de Rabat, Université Mohamed V Agdal, Rabat, Morocco

Full list of author information is available at the end of the article

were 2,500 g and 42 cm respectively (both < 3rd percentile), head circumference was 31 cm (50th percentile). She had neonatal hypotonia and seizures since her birth. At clinical examination at fifteen months of age, her weight was 12 kg (>95th centile), and her head circumference 52 cm (>95th centile). She had severe axial hypotonia and was unable to hold her head or sit down in addition to absent speech. She also had facial dysmorphism including frontal bossing, down slanting palpebral fissures, microstomia, long philtrum, prognathia, anteverted nostrils, low-set ears, short neck (Figure 1) and also bilateral clinodactyly of the fifth finger.

At 2 years and 3 months her length was 97 cm (>95th centile), weight 15 kg (95th centile), and head circumference 52 cm (>95th centile). She was still hypotonic, unable to hold her head or to sit down, and with absent speech. The cerebral MRI showed bilateral frontal cortical atrophy. The EEG showed epileptiform focal abnormalities disorganized background rythm of slow (2-3 Hz) waves.

Methods

Peripheral blood was collected from the patient and her parents. Informed consent was obtained from the patient's parents prior to implementation of the genetic studies.

Cytogenetics analysis

Cytogenetics studies were performed on metaphase chromosome preparations obtained from phytohemagglutinin stimulated lymphocyte cultures according to standard procedures. Chromosome analysis was carried applying RHG banding at a 400-band level as previously reported and according to the International System for Human Cytogenetic: Nomenclature ISCN 2013 [5,6].

DNA samples

DNA was extracted from whole blood using the QIAmp DNA Kit (QIAGEN) according to the manufacturer's instructions.

Methyl PCR

Methyl PCR was performed with Epitect Bisulfite Kit and EpiTect MSP kit according to the manufacturer's instructions (QIAGEN).

Array-based comparative genomic hybridization

aCGH was carried out using 180 K-oligonucleotide array (Agilent, San Clara, CA) with an average resolution of about 25 kb, the procedure for DNA digestion and hybridization were performed according to the manufacturer's instruction. For analysis of the result two databases were used respectively for the chromosomal localization: UCSC genome browser (http://genome.UCSC.edu) and for polymorphism control: database of genomic variants (http://dgv.tcag.ca/).

Fluorescent in-situ hybridization (FISH) analysis

FISH was performed on PHA-stimulated peripheral blood lymphocytes obtained from patient and both parents. BAC RP11-782D11 (located in 19p13.2p13.13) and CTD-2265021 (19q subtelomeric) probes obtained from CHORI (Oakland, CA) were used according standard protocols.

Results

The karyotype was normal and presence of Angelman syndrome was excluded by methylation specific PCR (MSPCR) (data not shown). In the absence of any etiological diagnosis, array-CGH analysis identified a 1.45 Mb deletion at 19p13.2p13.12 in the patient

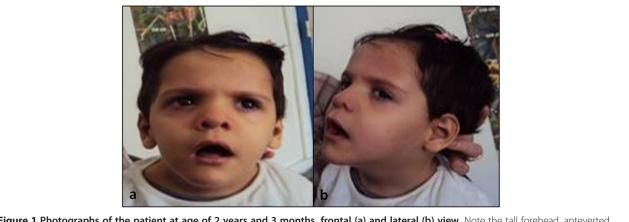

Figure 1 Photographs of the patient at age of 2 years and 3 months, frontal (a) and lateral (b) view. Note the tall forehead, anteverted nares, thin upper lip, anteverted ears and long philtrum.

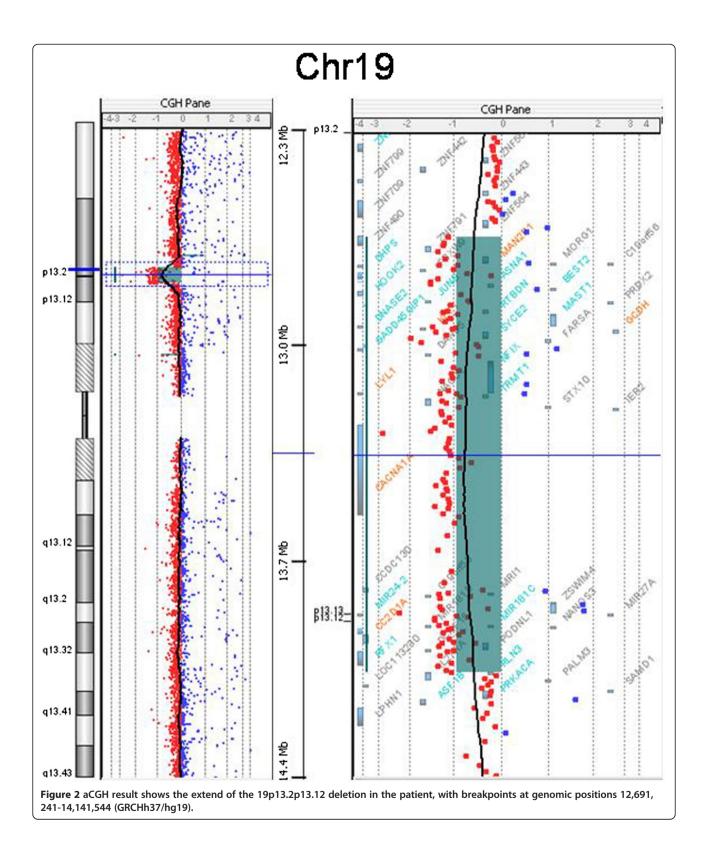

(Figure 2): 46,XX.arr[hg19]19p13.2p13.12(12,691,241-14,141,544)x1, GRCHh37/hg19. The deleted region included 44 genes. Except for polymorphic regions, no copy number alterations were observed in other chromosomes. Because of the necessity to compare with other cases we reanalyzed with the hg 18 Build 36 version and the breakpoints were: 12,552,241-14,002,544. (NCBI36/ hg18) The deletion was confirmed by FISH analysis (Figure 3), and is considered to be do novo since neither parent carries the deletion (data not shown). We report here, a 1.45 Mb microdeletion 19p13.2p13.12 in a child with overgrowth and multiple congenital anomalies. This deletion encompasses 44 genes from which only seven (MAN2B1,RNASEH2A, KLF1, GCDH, NFIX, CAC-NA1A, and CC2D1A) were OMIM genes and reportedly as involved in human diseases.

Conclusion

Microdeletion 19p13 has been rarely reported in the literature [1-4]. This region has a high gene density and this is most likely the reason why deletions in this region are associated with a severe phenotype. Actually with the development of the chromosomal microarray analysis technology there has been a little increase in the number of reported cases with a microdeletion 19p13 [4]. The clinical features common to

our patient and the cases reported before [1,2,4] are psychomotor and language delay, intellectual disability, seizures, hypotonia, skeletal anomalies and facial dysmorphism (Table 1).

The four cases share approximately a 300-kb shortest region of overlap (SRO) including NFIX1 and CAC-NA1A genes (Figure 4). This region had never been described as a copy number polymorphism (CNP) in the database of genomic variants (http://dgv.tcag.ca). NFIX [Nuclear Factor IX (CCAAT-binding transcription factor)] (OMIM 164005), a member of the nuclear factor I (Nfi) family of transcription factors, is highly expressed in the developing mouse brain and an essential gene for normal brain and skeletal development [5,7]. NFIX deficient mice show enlargement of the lateral and third brain ventricles and partial agenesis of the corpus callosum [7,8]. Our patient and the case of Auvin et al. [2] showed advanced bone age. Lysy et al. [1] reported craniosynostosis and kyphosis in their patients. The phenotype associated with NFIX haploinsufficiency may occur with variable penetrance because the third case reported by Bonaglia et al. [4] does not show any of these malformations. Other study demonstrates that NFIX deletion and its nonsense mutation (c.179T_C (p.Leu60Pro) and c.362G_C (p.Arg121Pro)) are associated with a novel clinically recognizable overgrowth

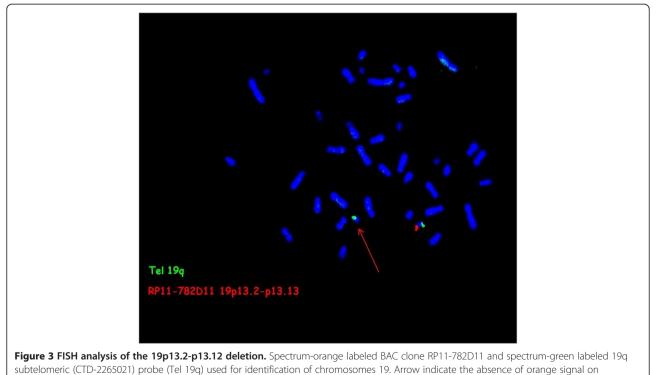

chromosome del(19)(p13.2 ~ 13.12p13.2 ~ 13.12).

Patient	Present patient	Bonaglia et al. [4] Patient 3	Auvin et al. [2]	Lysy et al. [1]	Clinical score
Gender	Female	Male	Male	Female	
Chrom.region	19p13.2-p13.12	19p13.13-p13.12	19p13.13	19p13.2-p13.13	
Deletion size Mb	1.45 Mb	1.5 Mb	664 Kb	3 Mb	
Position (hg18)	12.55-14.00	12.87-14.15	12.61-13.28	10.25-13.18	
At birth					
Weight	< 3rd	< 3rd	Normal	-2SD	
Length	< 3rd	< 3rd	Normal	-2SD	
OFC	50th	10-15th	Normal	-2SD	
At last evaluation					
Age	2 ^{3/12} years	7 years	2 years	3 ^{8/12} years	
Weight	>95 th	50th	+2SD	-2SD	
Length	95 th	75th	+3SD	-2SD	
OFC	95 th	50th	+2,5SD	-2SD	
Clinical features					
Hypotonia	Severe	+	+	+	4/4
Psychomotor delay	+	Moderate- severe	+	+	4/4
Language delay	+	+	+	+	4/4
Seizure/EEG anomalies	+	+	+	+	4/4
Hearing loss	-	Bilateral conductive	-	Bilateral threshold 60 dB	2/4
Skeletal	Advanced bone age	Scoliosis	Advanced bone age	Craniocynostosis with left spleno-orbital dysplasia	4/4
Extremities	Clinodactyly V	ClinodactylyV right hand, left I and II toes overlapping bracydactyly	-	-	2/4
Facial features					
Brachycephaly	+	+	-	-	2/4
Philtrum	long	long	-	-	2/4
Nose	Anteverted nares	Anteverted nares	Flat	-	3/4
Ocular anomalies	Strabismus	-	-	strabismus	2/4

Table 1 Summary of clinical features and cytogenetic characteristics of the reported patients with 19p13 deletion overlapping with our patient

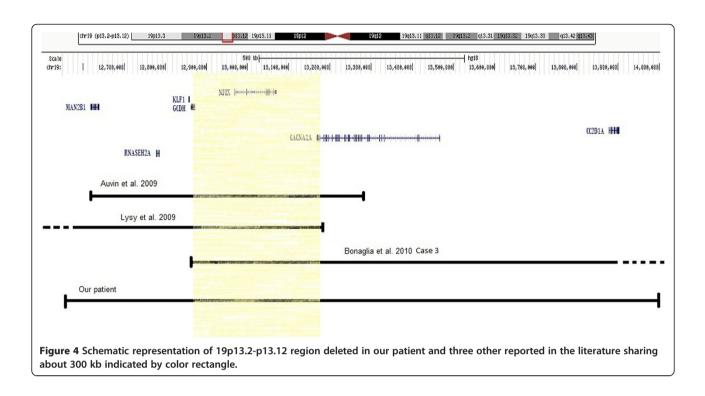

syndrome like Marshall-Smith and Sotos like Syndrome [8,9]. The *CACNA1A* gene (calcium channel alpha 1A subunit) (OMIM 601011) is involved with the voltage–dependant Ca 2+ channels and has been reported in association with epilepsy and chronic neurological disorders, haploinsufficiency of this gene has been suggested to be responsible for epilepsy and infantile spasms [10,11]. Recently Marangi et al. report a deletion 19p12.13-p13.13 encompassing the first exon of the *CACNA1A* in a patient with EEG focal anomalies and suffering from febrile seizures [12]. In addition *CACNA1A* gene has been involved in the occurrence of developmental delay [13,14]. We suggest that *CAC-NA1A* gene deletion is likely responsible for the epileptic seizures in our patient.

In addition through this case report, we want to focus on the importance of a (aCGH) as a first-tier diagnostic step for patients with developmental disabilities and/or multiples congenital anomalies as reported by several scientific papers [15-18].

This report gives more information for the recently identified 19p13 deletion syndrome and clarifies the clinical implication of genes in the involved chromosomal region. Also, our paper may contribute to a better understanding of the genotype-phenotype correlation in cases with deletion in 19p13 and particularly in the involvement of *NFIX* and *CACNA1A* genes in overgrowth, epilepsies and developmental delay.

Consent

Written informed consent was obtained from the patient's parents for publication and accompanying images of this case report. A copy of the written consent is available for review by the Editor-in-Chief of this journal.

Competing interest

The authors declare that they have no competing interests.

Authors' contribution

AN carried out the molecular genetic studies and drafted the manuscript. SCE helped to draft the manuscript, SM, CB and PJ participated in the molecular genetic studies and helped to draft the manuscript, SA participated in the design of the study and AS helped to draft the manuscript. All authors read and approved the final manuscript.

Acknowledgements

The authors would like to gratefully acknowledge the patient and her parents for their collaboration.

Author details

¹Département de Génétique Médicale, Institut National d'Hygiène, Rabat, Morocco. ²Centre de génomique humaine, Faculté de médecine et de pharmacie, Université Mohammed V, Rabat, Morocco. ³Faculté des Sciences de Rabat, Université Mohamed V Agdal, Rabat, Morocco. ⁴Laboratoire de Génétique Médicale, Centre Hospitalier Universitaire, Nancy, France.

Received: 26 March 2014 Accepted: 21 May 2014 Published: 5 June 2014

References

- Lysy PA, Ravoet M, Wustefeld S, Bernard P, Nassogne MC, Wyns E, Sibille C: A new case of syndromic craniosynostosis with cryptic 19p13.2-p13.13 deletion. Am J Med Genet A 2009, 149A(11):2564–2568.
- Auvin S, Holder-Espinasse M, Lamblin MD, Andrieux J: Array-CGH detection of a de novo 0.7-Mb deletion in 19p13.13 including CACNA1A associated with mental retardation and epilepsy with infantile spasms. *Epilepsia* 2009, 50(11):2501–2503.
- Jensen DR, Martin DM, Gebarski S, Sahoo T, Brundage EK, Chinault AC, Otto EA, Chaki M, Hildebrandt F, Cheung SW, Lesperance MM: A novel chromosome 19p13.12 deletion in a child with multiple congenital anomalies. *Am J Med Genet A* 2009, 149A(3):396–402.
- Bonaglia MC, Marelli S, Novara F, Commodaro S, Borgatti R, Minardo G, Memo L, Mangold E, Beri S, Zucca C, Brambilla D, Molteni M, Giorda R, Weber RG, Zuffardi O: Genotype-phenotype relationship in three cases with overlapping 19p13.12 microdeletions. *Eur J Hum Genet* 2010, 18(12):1302–1309.
- Simons A, Shaffer LG, Hastings RJ: Cytogenetic nomenclature: changes in the ISCN 2013 compared to the 2009 edition. Cytogenet Genome Res 2013, 141:1–6.
- Aboussair N, Jaouad IC, Dequaqui SC, Sbiti A, Elkerch F, Yahya B, Natiq A, Sefiani A: Cytogenetic analysis of 5572 patients referred for suspected chromosomal abnormalities in Morocco. *Genet Test Mol Biomarkers* 2012, 16(6):569–573.
- Driller K, Pagenstecher A, Uhl M, Omran H, Berlis A, Grunder A, Sippel AE: Nuclear factor I X deficiency causes brain malformation and severe skeletal defects. *Mol Cell Biol* 2007, 27(10):3855–3867.
- Malan V, Rajan D, Thomas S, Shaw AC, Louis Dit Picard H, Layet V, Till M, van Haeringen A, Mortier G, Nampoothiri S, Puseljić S, Legeai-Mallet L, Carter NP, Vekemans M, Munnich A, Hennekam RC, Colleaux L, Cormier-Daire V: Distinct effects of allelic NFIX mutations on nonsense-mediated mRNA decay engender either a Sotos-like or a Marshall-Smith syndrome. *Am J Hum Genet* 2010, 87(2):189–198.
- Yoneda Y, Saitsu H, Touyama M, Makita Y, Miyamoto A, Hamada K, Kurotaki N, Tomita H, Nishiyama K, Tsurusaki Y, Doi H, Miyake N, Ogata K, Naritomi K, Matsumoto N: Missense mutations in the DNA-binding/dimerization domain of NFIX cause Sotos-like features. J Hum Genet 2012, 57(3):207–211. HYPERLINK "http://www.ncbi.nlm.nih.gov/pubmed?term=Matsumoto%20N% 5BAuthor%5D&cauthor=true&cauthor_uid=22301465.
- Beauvais K, Cave-Riant F, De Barace C, Tardieu M, Tournier-Lasserve E, Furby A: New CACNA1A gene mutation in a case of familial hemiplegic migraine with status epilepticus. *Eur Neurol* 2004, 52(1):58–61.
- 11. Kors EE, Melberg A, Vanmolkot KR, Kumlien E, Haan J, Raininko R, Flink R, Ginjaar HB, Frants RR, van den Ferrari MD, Maagdenberg AM: Childhood epilepsy, familial hemiplegic migraine, cerebellar ataxia, and a new CACNA1A mutation. Neurology 2004, 63(6):1136–1137. HYPERLINK "http://www.ncbi.nlm.nih.gov/pubmed?term=van%20den%20Maagdenberg%20AM% 5BAuthor%5D&cauthor=true&cauthor_uid=15452324" HYPERLINK "http://www.ncbi.nlm.nih.gov/pubmed?term=van%20den%20Maagdenberg%20AM% 5BAuthor%5D&cauthor=true&cauthor_uid=15452324.
- Marangi G, Orteschi D, Vigevano F, Felie J, Walsh CA, Manzini MC, Neri G: Expanding the spectrum of rearrangements involving chromosome 19: a mild phenotype associated with a 19p13.12-p13.13 deletion. *Am J Med Genet A* 2012, 158A(4):888–893.
- Vahedi K, Denier C, Ducros A, Bousson V, Levy C, Chabriat H, Haguenau M, Tournier-Lasserve E, Bousser MG: CACNA1A gene de novo mutation causing hemiplegic migraine, coma, and cerebellar atrophy. *Neurology* 2000, 55(7):1040–1042.
- Guerin AA, Feigenbaum A, Donner EJ, Yoon G: Stepwise developmental regression associated with novel CACNA1A mutation. *Pediatr Neurol* 2008, 39(5):363–364.
- 15. Miller DT, Adam MP, Aradhya S, Biesecker LG, Brothman AR, Carter NP, Church DM, Crolla JA, Eichler EE, Epstein CJ, Faucett WA, Feuk L, Friedman JM, Hamosh A, Jackson L, Kaminsky EB, Kok K, Krantz ID, Kuhn RM, Lee C, Ostell JM, Rosenberg C, Scherer SW, Spinner NB, Stavropoulos DJ, Tepperberg JH, Thorland EC, Vermeesch JR, Waggoner DJ, Watson MS, Martin CL, Ledbetter DH: Consensus statement: chromosomal microarray is a first-tier clinical diagnostic test for individuals with developmental disabilities or congenital anomalies. Am J Hum Genet 2010, 86(5):749–764. HYPERLINK "http://www.ncbi. nlm.nih.gov/pubmed?term=Vermeesch%20JR%5BAuthor% 5D&cauthor=true&cauthor uid=20466091.

- Regier DA, Friedman JM, Marra CA: Value for money? Array genomic hybridization for diagnostic testing for genetic causes of intellectual disability. Am J Hum Genet 2010, 86(5):765–772.
- Yu S, Bittel DC, Kibiryeva N, Zwick DL, Cooley LD: Validation of the Agilent 244K oligonucleotide array-based comparative genomic hybridization platform for clinical cytogenetic diagnosis. *Am J Clin Pathol* 2009, 132(3):349–360.
- Xiang B, Zhu H, Shen Y, Miller DT, Lu K, Hu X, Andersson HC, Narumanchi TM, Wang Y, Wu BL, Li P, Li MM, Chen TJ, Fan YS: Genomewide oligonucleotide array comparative genomic hybridization for etiological diagnosis of mental retardation: a multicenter experience of 1499 clinical cases. J Mol Diagn 2010, 12(2):204–212.

doi:10.1186/1755-8166-7-40

Cite this article as: Natiq *et al.*: A new case of de novo 19p13.2p13.12 deletion in a girl with overgrowth and severe developmental delay. *Molecular Cytogenetics* 2014 **7**:40.

Submit your next manuscript to BioMed Central and take full advantage of:

- Convenient online submission
- Thorough peer review
- No space constraints or color figure charges
- Immediate publication on acceptance
- Inclusion in PubMed, CAS, Scopus and Google Scholar
- Research which is freely available for redistribution

) BioMed Central

Submit your manuscript at www.biomedcentral.com/submit